Stenosi Complessa





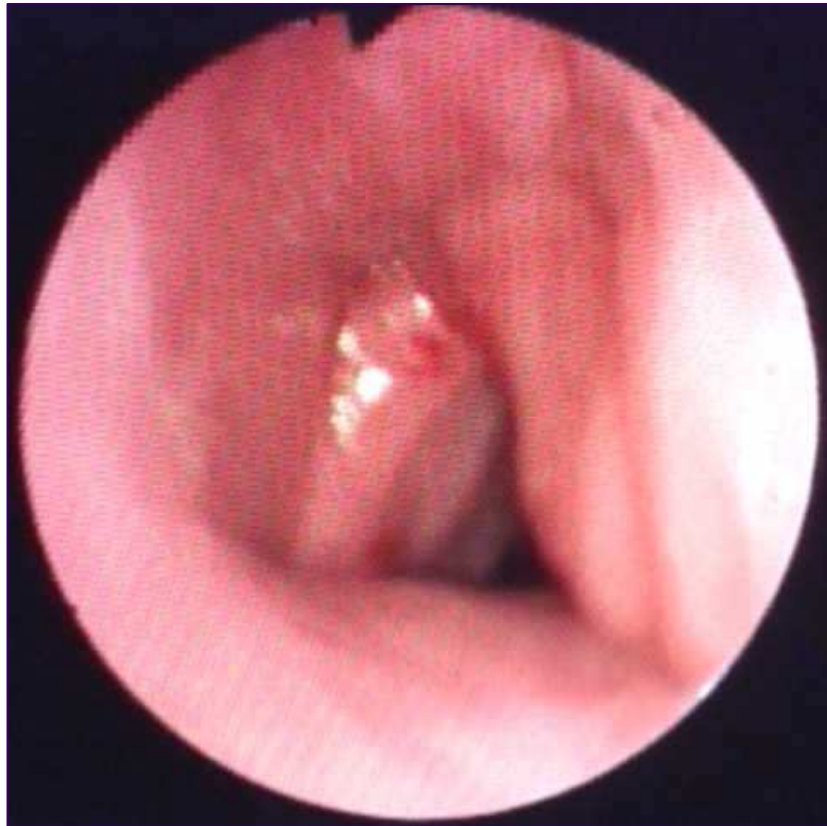

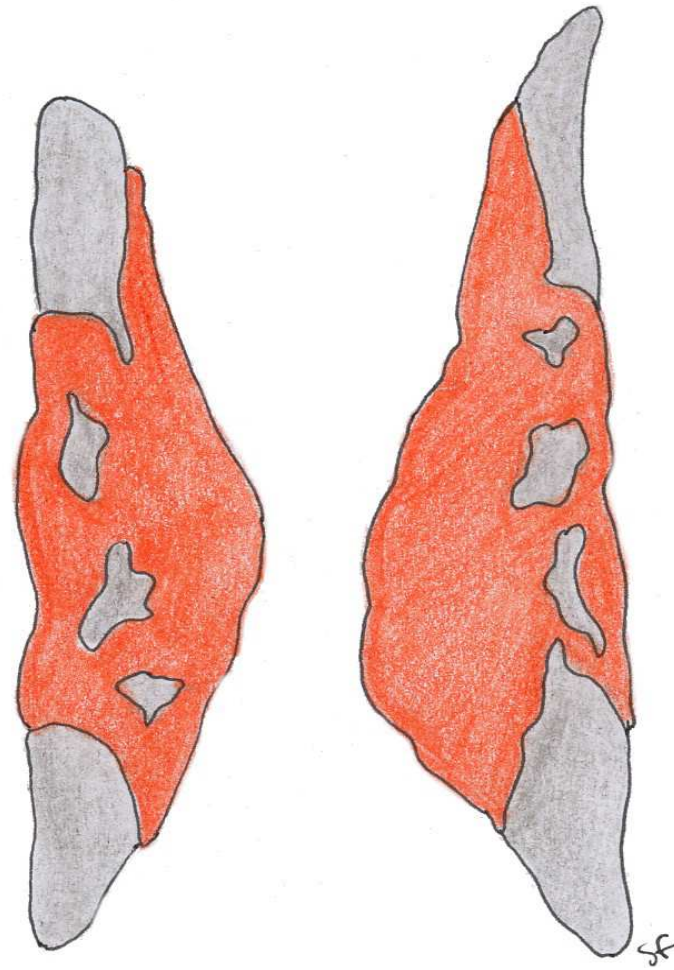

Stenosi Post-Intubazione: Eziologia

- Trauma
 - iatrogeno
 - ← pressione eccessiva della cuffia e/o movimenti della cannula
- Flogosi
- Infezioni
- ← Ristagno di secrezioni e/o saliva
- ← Reflusso gastroesofageo



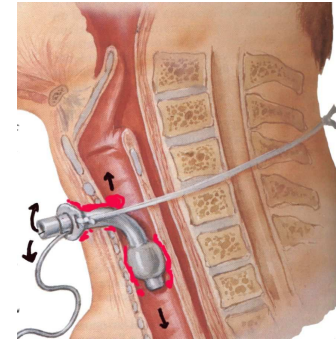

Management of post-intubation tracheal stenoses using the endoscopic approach

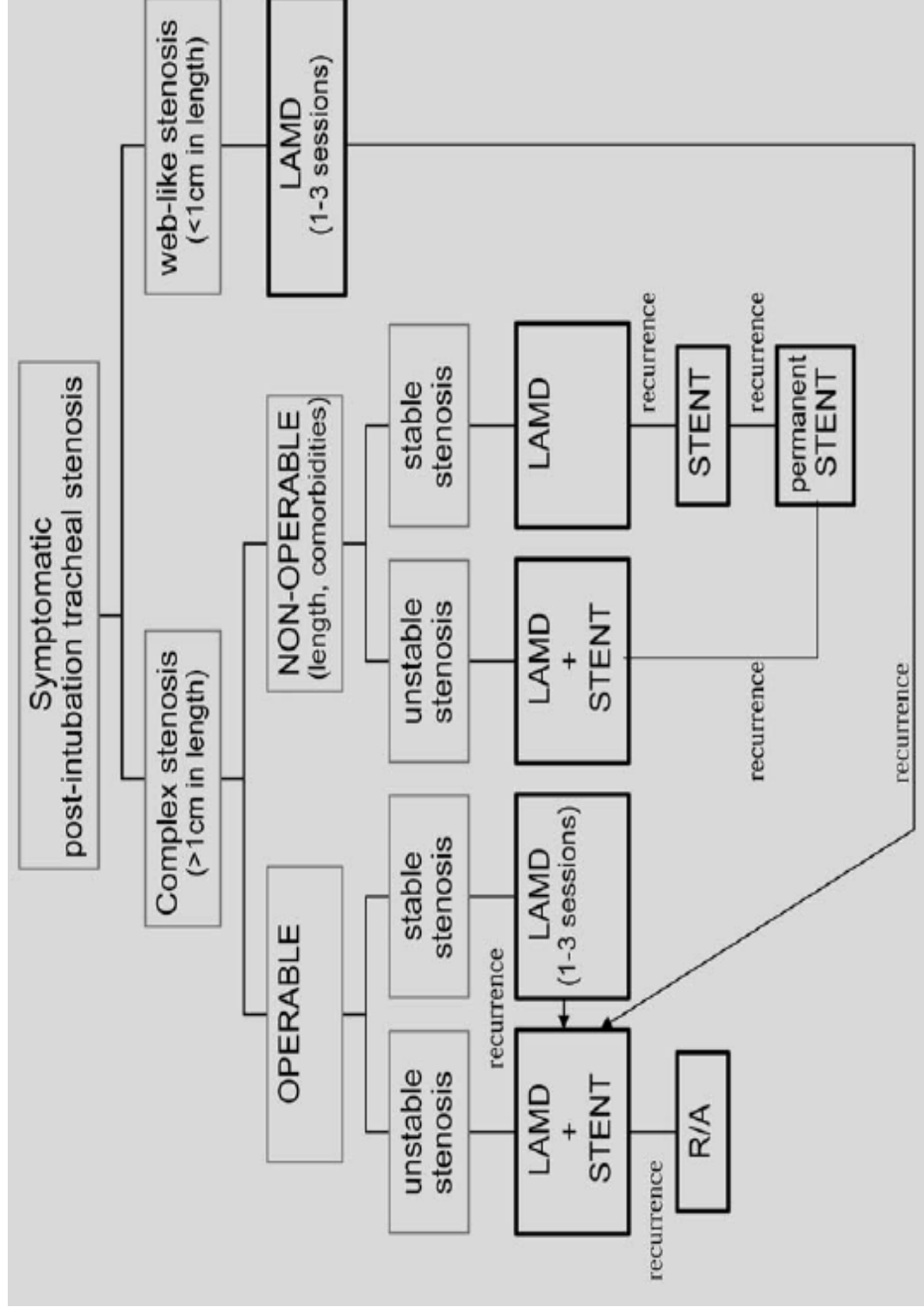

Tumori della Trachea



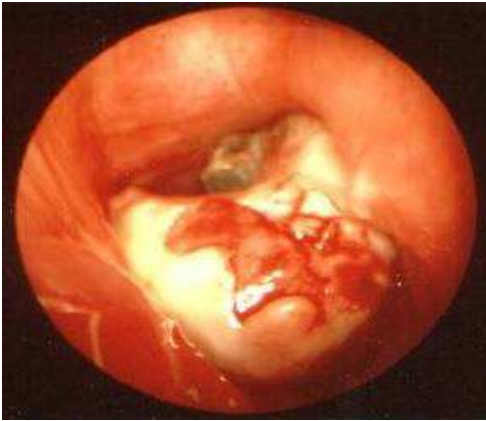

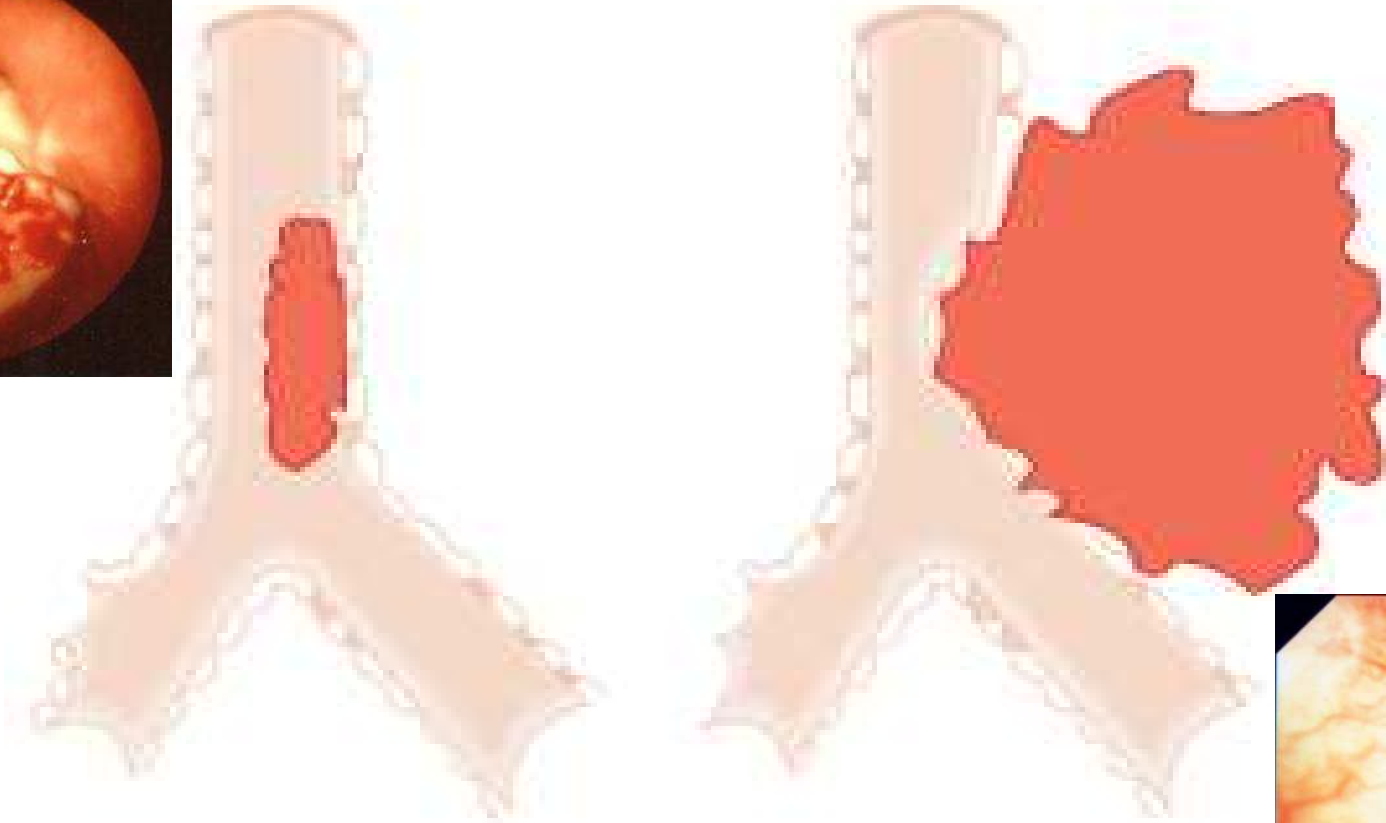

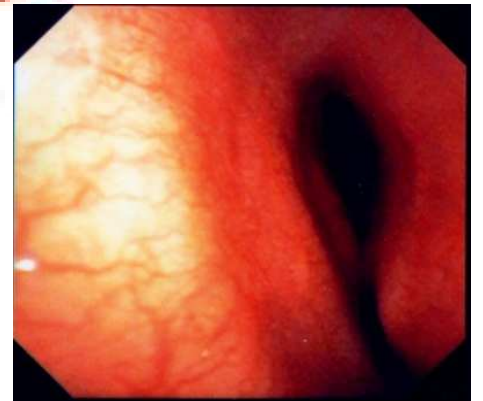

Plasmocitoma Extramidollare



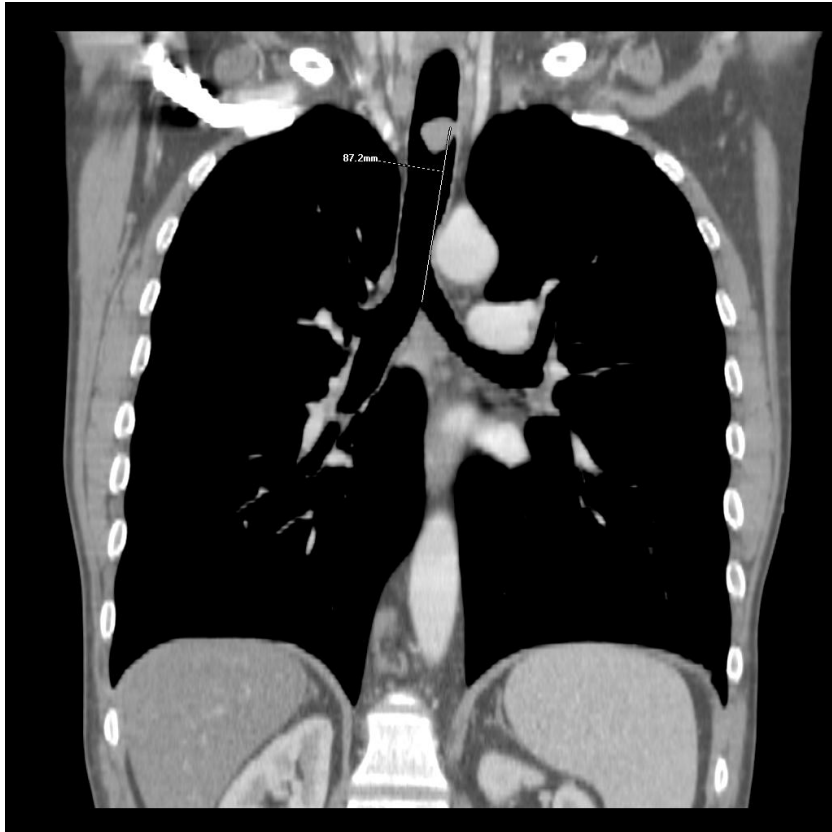

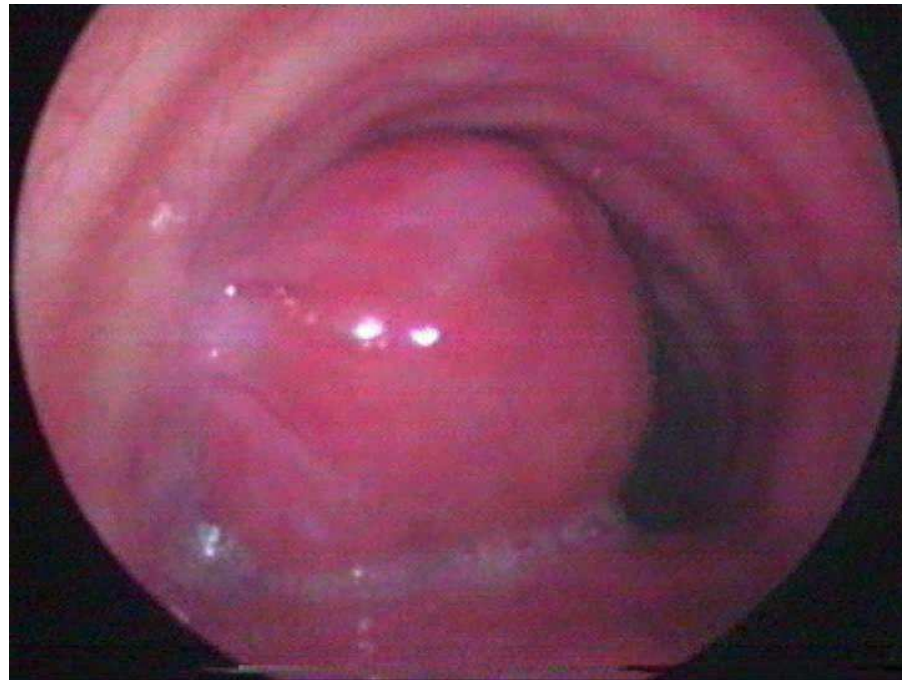

Fistola Esofago-Tracheale



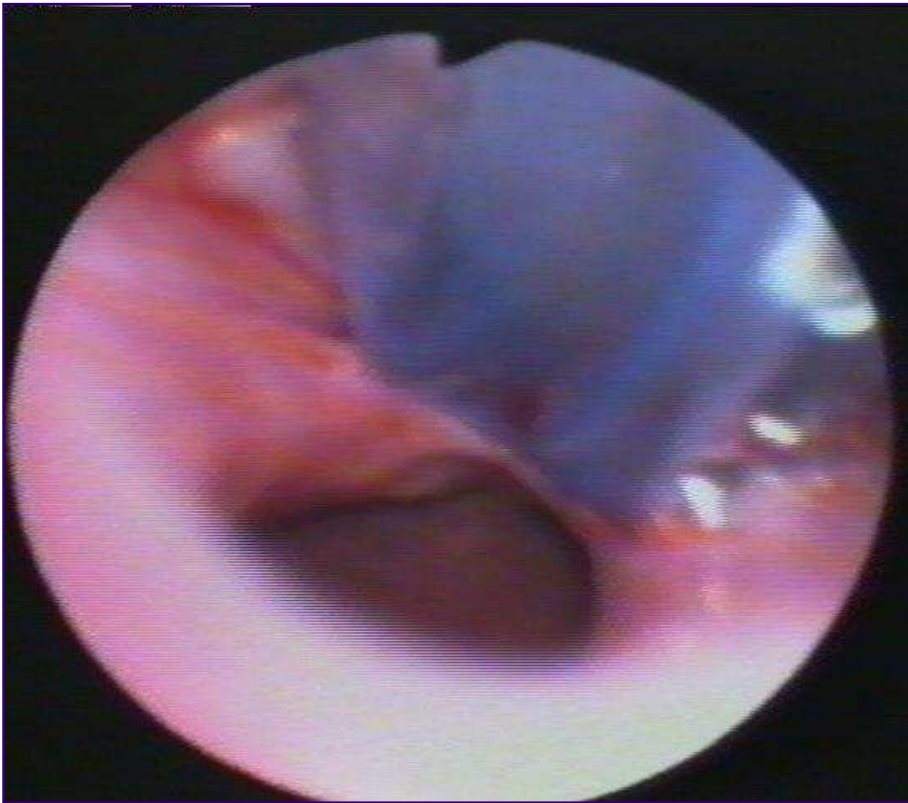

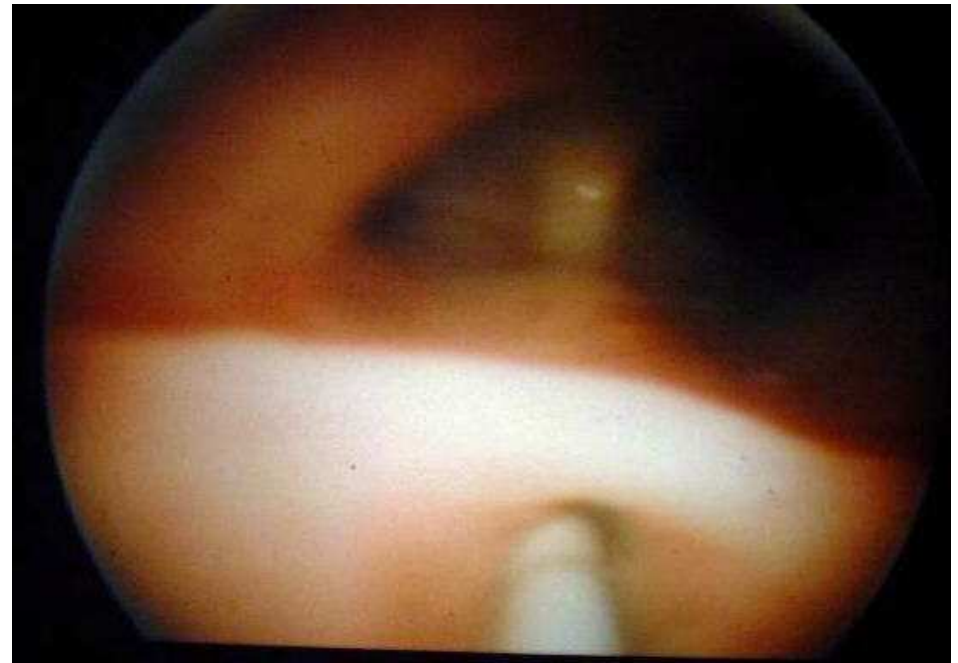

Fistola Esofago-Tracheale

